



21/6/07 Bilateral RB $\left\{ \begin{array}{l} \text{(Rt) Group B (multifocal)} \\ \text{(Lt) Group E} \end{array} \right.$

Progress after cycle of MDCEV $\rightarrow$ "

IACone $\rightarrow$ 3me (Rt) en,

Last IAC $\rightarrow$ 26/05/05

EVA $\rightarrow$

RE $\rightarrow$ Response not d.

LF $\rightarrow$ Regressed car, fish flesh regressed lens

No formal complaint

Planned for repeat (IAC)

$\rightarrow$ delayed $\rightarrow$ (to inform)

N $\rightarrow$ 09/07/05 Wednesday

Signature
Date: 09/07/05
Name: [illegible]
Title: [illegible]

12/6/25

Follow up Visit

EUA Junit-6

Previous Treatment:

Dr N. Loni / Dr Deep / Dr Sheena

F/u/c/o (12) partially regressed GPERB

Treatment

Right Eye

Left Eye

(1) Regressed Mf GPERB.

IAC

6 @ HDCEV. (March to July 2023)

2 @ augmented chemo. (Apr to May 2024)

(R) IAC - M - (4/11/24)

IVC

M+T - (26/5/25)

Intravitreal chemo

(NE) IAC 26/5/25 (and off) not doing
(M+T) VA 6/29 above
Response noted. Regressed scars.

Plaque brachytherapy/EBRT

Photodynamic therapy / Transpupillary thermotherapy



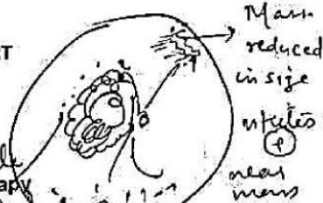

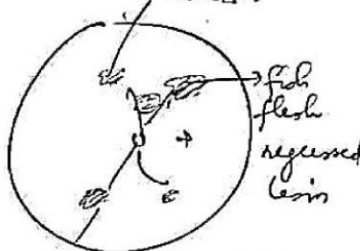

Carlyle 2/25

C/S/S

Dr Deep Repeat

Double drug

IAC (M+T)

wound 1A 7/25/25

(85) of Mycinovis

Dr.

Dr. Rajendra Prasad Centre for Ophthalmic Sciences
ALL INDIA INSTITUTE OF MEDICAL SCIENCES (AIIMS), New Delhi, 110029
Discharge Report
PROVISIONAL DISCHARGE CERTIFICATE

Patient ID: 10324587
 Name: Mrs. RESHMA ROSHANIL
 Age: 2 years 5 months 26 days / Female
 Address: A-2921 KIA VIVIAN BLOCK A JALPAIGURI 743001, INDIA
 Mobile No: 9876543210
 Date of Admission: 27/07/2023 01:00 PM
 Date of Discharge: 29/07/2023 03:21 PM
 OP No: A-013089-25
 Department: R. P. Centre (Eye Centre)
 Unit: Unit 11
 Bed No: 123
 Drug Allergy, if any :- []

ICD Code: C69.2
ICD Description: Malignant neoplasm of retina

ICD Code: C69.2
 ICD Description: Malignant neoplasm of retina

Vision: NO SE
 Ocular: RE: VA AT LEAST 1/100, LARGEST 6/19 AT 50 CM, IOP DIGITALLY NORMAL. LE: VA AT LEAST 1/100, LARGEST 6/19 AT 50 CM, IOP DIGITALLY NORMAL.

Vision: NO SE
 Ocular: RE: VA AT LEAST 1/100, LARGEST 6/19 AT 50 CM, IOP DIGITALLY NORMAL. LE: VA AT LEAST 1/100, LARGEST 6/19 AT 50 CM, IOP DIGITALLY NORMAL.

Vision: NO SE
 Ocular: RE: VA AT LEAST 1/100, LARGEST 6/19 AT 50 CM, IOP DIGITALLY NORMAL. LE: VA AT LEAST 1/100, LARGEST 6/19 AT 50 CM, IOP DIGITALLY NORMAL.



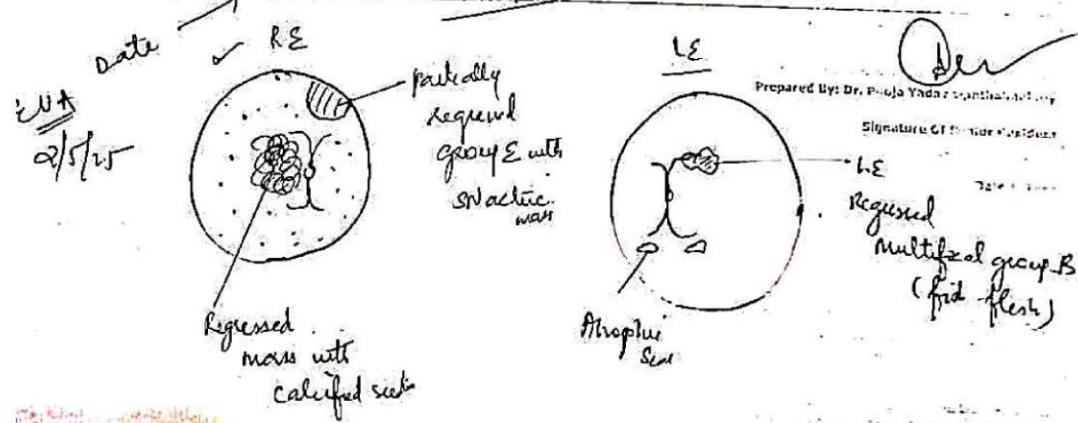

Prepared By: Dr. Pooja Yadav
 Signature of the Doctor: [Signature]
 Date: 12/6/25

CSC on 22/4/25 -

10.8 > $\frac{11,190}{\text{MVC} - 9140}$ < 1.52

USG-aluminum (N)



25/4 @ 8 PM.

USG - (N) Study

11 > $\frac{10,500}{\text{MVC} - 7900}$ < 2.22

IAC =

dependent to
be taken
on 30/4/25

O/E:

• activity (N)

• vitals (N)

Urine R/m - WBC - 0
RBL - 0
US - Stone

U/Cut
RF7 - 11/0.18

Ca/PO₄ - 9.5/5.5

LF7 (N)

CXR - (N)

RS - Conducted Sonds (+)

no local
Smelling

US - normal

PA - Soft, no distension
non-tender

wt - 12.5 kg

Plan: 1) ~~Supp~~ ^(225mg/5ml) AMOXICLAV 3.5ml ✓-✓-✓ x 3 more days
2) Syp. Moxidectin - to Gentamicin
Cont. 1cm - SOS.

1/5/25

EUA done + unit 6

Dr Bhama / Dr N. Loni / Dr Abhishek

- Total chemo = 8 @
60 SDCPV + 20 HDCEV
(last 7/2/23) (last 15/5/24)

- IAC (M) 4/11/24
(M+T) (12/2/25)



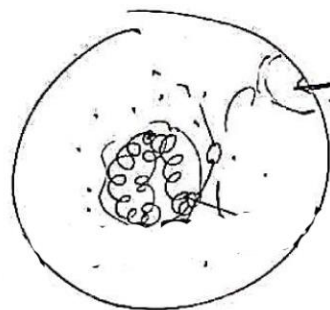

Active
max.
SN.
ingested
calcified
seeds
bump



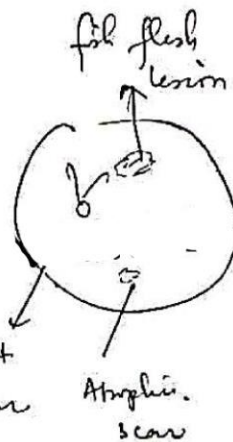

flat
scar
Atrophic
scar

clfw Dr. Loni

Repeat Double Drug IAC
(Met)

17/6/25

on f/u visit page

[Signature]



अ० भा० आ० सं० अस्पताल / A.I.I.M.S. HOSPITAL
बहिरंग रोगी विभाग / Out Patient Department

अस्पताल के अन्दर धूम्रपान करना है। / SMOKING IS PROHIBITED IN HOSPITAL PREMISES



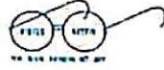

बाल चिकित्सा विभाग
UHID: 106554887
Dept No: 20230030006681
रोगी का नाम / ROSHANI ROSHANI

कमरा / Room
C-209
Queue / संख्या
F26
Unit-III Paediatric

OPR-6

D/O SUBHASH KUMAR
2Y 4M 4D / F (11/11/21)
A- 282 EKTA Vihar Block-A JAIPUR EXT
BADARPUR DELHI INDIA
General Rs 0



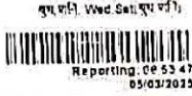

Reporting: 09:53:47
05/03/2023

बहिरंग रोगी संज्ञा सं./O.P.D. Regn. No.	
आयु Age	पता/Address

निदान/Diagnosis

दिनांक/Date
15-12-2022

N/v on 24/03/25
+ 8PM
Poc. Discharge
C

बाल चिकित्सा विभाग



No: 20230030006681

रोगी का नाम / ROSHANI ROSHANI

D/O SUBHASH KUMAR
2Y 5M 25D / F (11/11/21)
A- 282 EKTA Vihar Block-A JAIPUR EXT
BADARPUR DELHI INDIA

Queue / संख्या
F18
Unit-III, Paediatric

बुध, गुरु, बुध, शनि



N/v - 30/4/2025

12-12-2022

N/v → 09/07/25
Ritisha Singh
DM Resident
Pediatric Oncology
AIIMS - New Delhi



CLEAN AND GREEN AIIMS / एक का गैरी संकलन
अंगदान-जीवन का बहुमूल्य उपहार / ORGAN DONATION - A GIFT OF LIFE
O.R.B.O., AIIMS, 26588360, 26593444, www.urbo.org Helpline - 1060 (24 hrs service)



③ NUB^m SALINE NS 3ml
✓ — ✓ — ✓

→ NASOCLEARK 2° B/L nicht in GID

1) Symp. MAXTRA x 3 days
5ml ✓ — ✓ — ✓

• Darmer Signs

① Filmi nicht dick

ATTN: 26/4/2025
RECEIVED
DATE: 26/4/2025

N/V - 30/4/2025
wid



vision

gentle derby

To

STP optometry

Kindly ^{forward} continue vision testing for this patient.

→ The decision on JAC / systemic chemotherapy / emulsions ophthalmology

Chloro
STP.O

16/4/25

B/L

R/B

Ⓡ gp B - multifocal
Ⓛ gp C

h/o recurrent abdominal pain / chest pain -

Ⓛ side

Visual ER - 22/4

a/w Ferr - 2 day
Cough ⊕

• no FB

• no abd. distension

activity - Ⓢ



22/4 → Started
on Augmentin

VBG / LF-1 / RF-
A

4/3/25

(114.)

Full 1 unit 6 (Pr of Beaumont Dr Lomi)
Dr N. G. G. G.

Ocular Prosthesis:

Double Eng. IAC - 12/12/24
SIP NT 28/1/25 -
Total Schenck's - last 11/1/25

- ② partially regressed qpr RB
- ③ Regressed multiple qpr B

15/3/25
15/3/25 IAC RLE

Low Vision Trial:



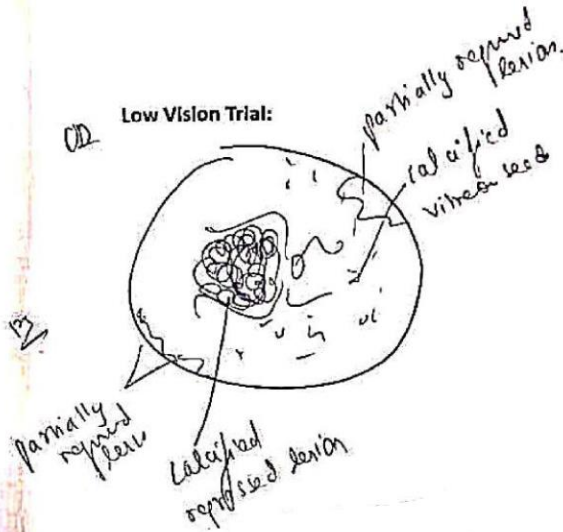

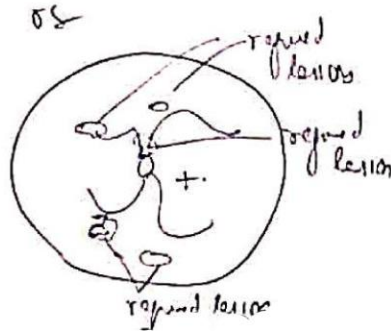

4th floor
PHDU

CIDW Dr Lomi

ADV: B/E EIO nighin over x schenck

ADV: (R) Repeat IAC (M+T)

(880257840)
C. G. G. G.

DOA: 15/3/25
Word 1A
7:30 AM

17/3/25
Word 1A
7:30 AM

Dr. Rapachew
Glow.

50C / 4957/25

ब० रो० वि० कार्ड
OPD Card

अनुभाग व दिन
Section and Day
बुधवार व शनिवार VI
कमरा नंबर
Cabin No. 26B

डा० राजेन्द्र प्रसाद
अ० म० आर्यु० सं०
Dr. Rajendra Prasad
A.I.I.M.S., New Delhi
यू०एच०आई०डी० सं०
UHID No.

रोगी का नाम
Name of the Patient
Roshani

4m/1-

DATE: 10/03/23
UHID: 10A54987
Dept No.: 20230050026031
Clinic No.: 2023/00/64
ROSHANI
D/O: SUDHASH KUMAR
Address: A-282 EKTA VIHAR BLOCK-A JAITPUR EXT BADARPUR, DELHI

DATE: 10/03/23
Ocular No.: 115
Ocular Onco.: 115
Unit: VI
MON, THU
Room No.: 115

दिनांक DATE	निदान DIAGNOSIS
10/3/23	उपचार Treatment C/D/W NRC Unit 6 → (R) intraocular mass, enhancement (+) → NO ON / delusl Extention → (L) small polypoidal like lesion near optic disc. → NO ON / delusl Extention Enhancement (+) [B/L IO RB] Adv. Date for EOA (RA) clinic 2pm 142 10-3-23 07:57 AM 8:00 AM

कृपया इस कार्ड को सुरक्षित रखें तथा अस्पताल में दिखाने के समय हर वक्त साथ लायें।
Kindly keep this Card safely and bring it on your follow-up visits.

- धूमपान निषेध 1. No Smoking
- कूड़ा कर्कट केवल कूड़ेदान में ही डालें 2. Use Dustbin
- थूकिये नहीं 3. No Spitting

नोट - Breakfast at 9 am

5/3/25

b/L RB - ^{MD} ~~②~~ ^① ~~ppR~~ (mutated),
① ~~ppE~~

→ progression fast cycles CEV

* IAC done twice in R eye
TTT done in L eye

GUA (4/22)

①

②

→ ① partially regressed
ppERB

Regressed multifocal
ppR

→ 6th IAC (KE)
done on
12/2/25

* advised for ② IAC
(M+T)

4/3: b/L
↳ dysmaturer
multifocal

⇒ C/O ulceration of R.E. upper right

Also cold / cough (C)

Clayw Prog-R Setb

Adv

ABH

→ ~~RB1 gene mutation~~

1. Mupirocin @ LATOS

X 7 days

2. Povidone drops 1° blepharitis
TDS

3. Sympetidine (Kag) 5ml

3x100

X 5 days

AIMS FREE GENETIC PHASE
NAME: 5/3/25
DATE: 5/3/25
BY: _____

दिनांक - Date

उपचार - Treatment

11/2023

06/16 SR Pediatrics

90 persistent respiratory symptoms
No pneumonia [at 1 1/2 months age - admitted for 2 weeks
on & off cough/coryza :: August
No rehospitalization → ill at home → details
not clear.

o/e: HR = 136/min RR = 36/min
CF = sounds peripheries = warm

chest = unclouded sounds

on medication

URI multiple times

under wheeler

AIIMS FREE GENERIC PHARMACY
(✓) MEDICINE RECEIVED

NAME: [Signature]
DATE: [Signature]
SIGN: [Signature]

① Syg Napfen 2 ml HR x 3 days

② Pediatric pulmonology opinion
L Wed / Sat.

③ Chest XRay

④ Nasonex 20 q 4 hourly
x 5 days

⑤ Syg PCM (5ml = 125mg)

5.5 ml po

stat max q 6 hourly

SENIOR RESIDENT
DEPARTMENT OF PEDIATRICS
R.P.C. HDU
AIIMS

SR Peds.

नेत्र ईश्वरीय सर्वश्रेष्ठ उपहार है जिनका मनुष्य जीवन में दान करना परमश्रेष्ठ है।
इनकी पूर्ण रक्षा कीजिए ताकि ये आपकी रक्षा कर सकें।

Eyes are God's most precious gift to man kind and eye donation is the most noble deed.
Take full care of them so that they can take care of you.